



# Pulmonary atresia with a ventricular septal defect



Bristol Royal Hospital  
For Children



## Normal Heart:



## Pulmonary atresia with a ventricular septal defect:



Images courtesy of



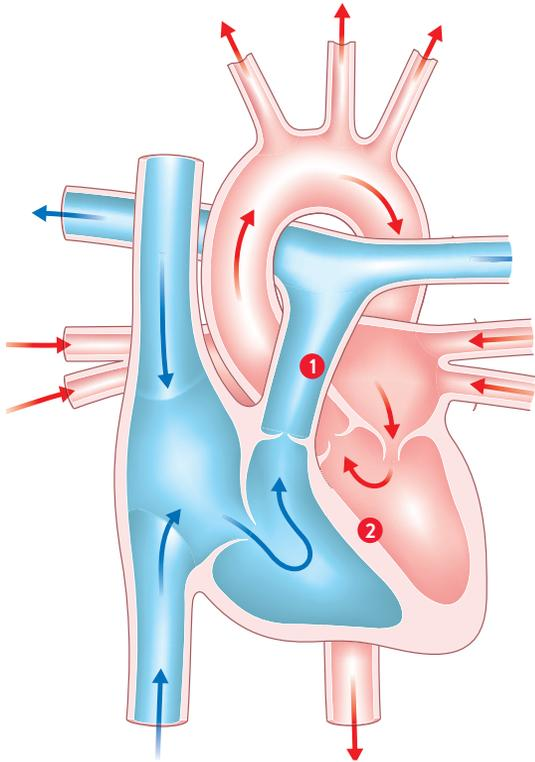

1 Pulmonary artery 2 Ventricular septum



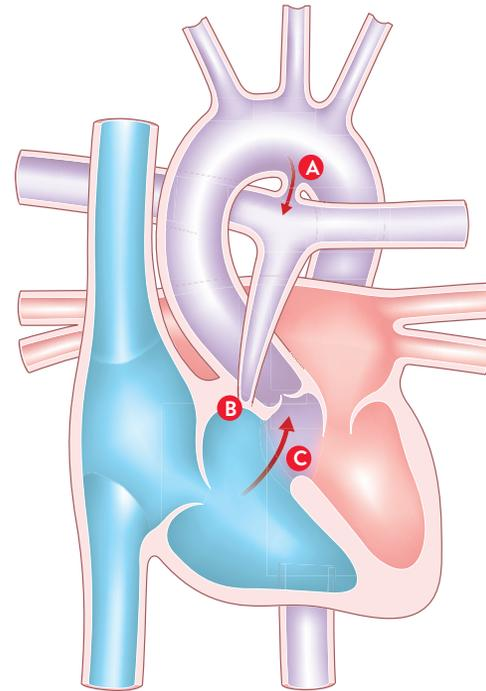

A The duct B Blocked pulmonary valve C Ventricular septal defect



If you have any questions or are concerned please contact the Cardiac Nurse Specialists at Bristol Royal Hospital for Children on:

**0117 342 8286** or **0117 342 8578** 08:00-16:00  
Monday to Friday

Or contact Dolphin Ward on: **0117 342 8332**

Useful Website: [www.swswhd.co.uk](http://www.swswhd.co.uk)



Bristol Royal Hospital  
For Children



If you would like to give a donation or fundraise to support Dolphin Ward please contact The Grand Appeal, the Bristol Children's Hospital Charity on 0117 927 3888 or email [hello@grandappeal.org.uk](mailto:hello@grandappeal.org.uk)

[www.grandappeal.org.uk](http://www.grandappeal.org.uk)



TheGrandAppeal



thegrandappeal



thegrandappeal